## Glossary And Pictures Of Clinical Manifestation Of Cutaneous Adverse Drug Reaction

## **Acneiform Eruption**

Rash resembling acne

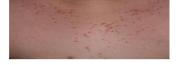

### Alopecia

Excessive hair loss

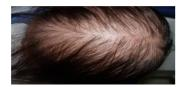

## **Erythema multiforme**

Target lesions comprising of a dark central spot surrounded by a pale halo which is then surrounded by a red ring, occasionally blister at the centre.

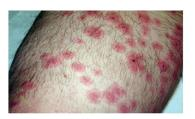

## **Erythema nodosum**

Painful deep red nodules over the legs

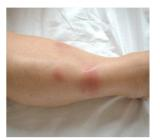

## Fixed drug eruption (FDE)

A few, round erythematous patch, blisters or erosions over the lips, face, hands, feet and genitalia. FDE recurs at the same sites and may extend to other areas if the drug is taken again.

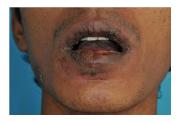

## Maculo-papular rash (exanthem)

Generalised small red macules and papules

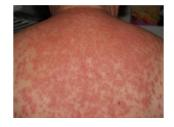

# **Photosensitivity**

Erythema or rash over sun exposed areas.

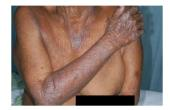

## **Pigmentary changes**

Colour changes of skin, hair, nails and mucous membranes.

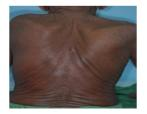

#### **Pruritus**

Itch of the skin without rash

## **Purpura**

Non-blanching, dark red macules or bruises due to bleeding from small blood vessels.

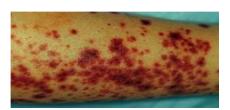

## **Toxic epidermal necrolysis**

Life-threatening variant of Stevens-Johnson Syndrome with large areas of denuded skin

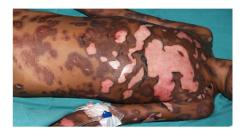

## **Stevens-Johnson Syndrome**

Serious variant of erythema multiforme with involvement of more than 2 mucous membranes (oral/ eye/ genitalia)

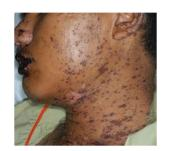

## Urticaria

Eruption of wheals/ hives lasting less than 24 hours

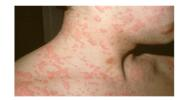

# Angioedema

Swelling of the mucous membrane (oral/ eye/ genitalia). May be associated with laryngeal oedema if severe.

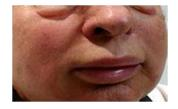

## Vasculitis

Palpable purpura

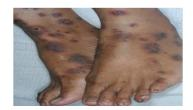

## **Vesiculobullous reaction**

Blistering eruption of the skin

